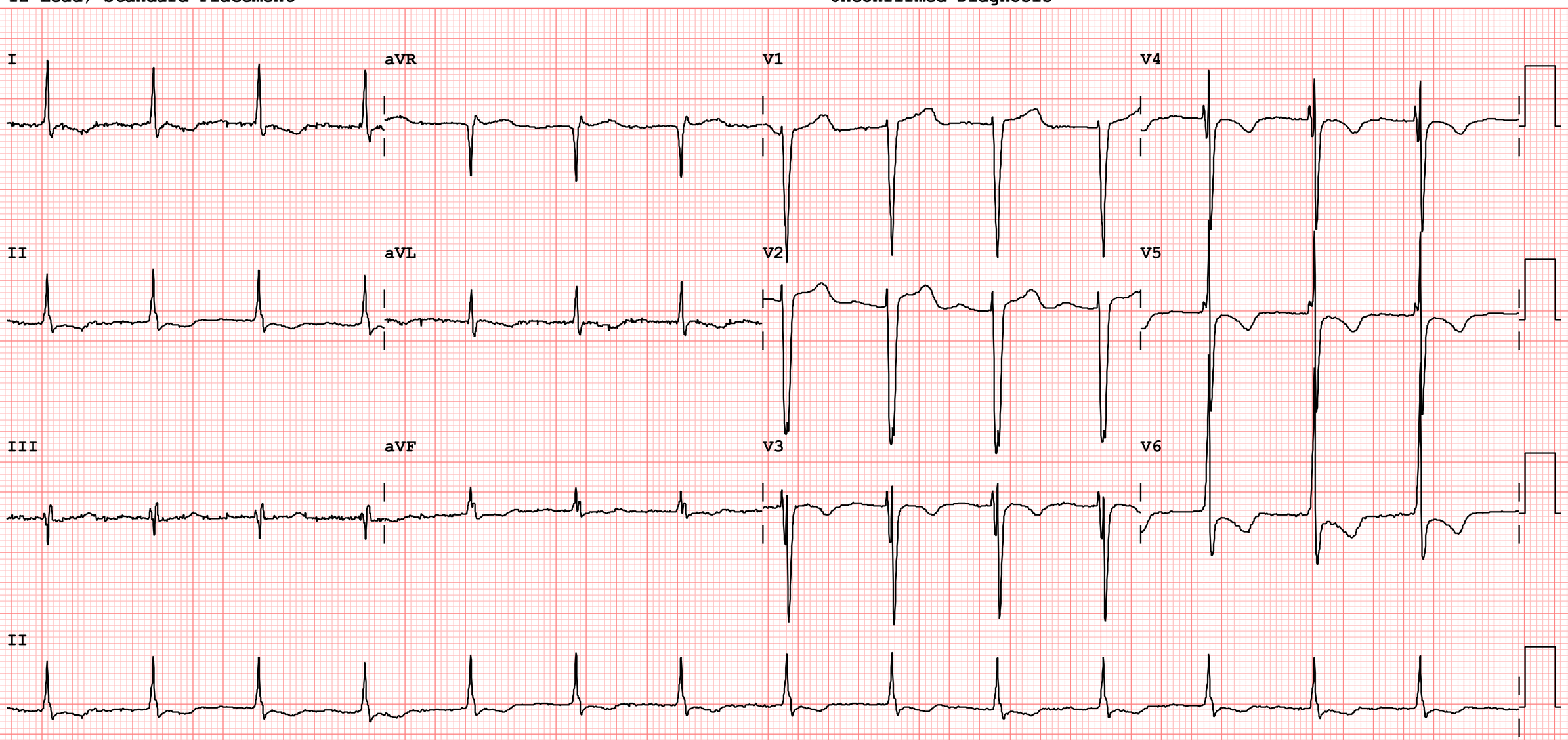
**POLAMARI PREMANNA** 19/01/2024 13:30:42

88 Years Male SRINIVASA HEART CENTRE,HNK,WGL.

| | | | |
|---|---|---|---|
| Rate | 86 | . ACCELERATED JUNCTIONAL RHYTHM | absent P waves, accele'd V-rate |
| RR | 698 | . ABNORMAL R-WAVE PROGRESSION, LATE TRANSITION | QRS area<0 in V5/V6 |
| PR | | . PROBABLE LVH WITH SECONDARY REPOL ABNRM | multiple LVH criteria |
| QRSD | 106 | . ANTERIOR ST ELEVATION, PROBABLY DUE TO LVH | ST >0.20 mV in V1-V4 & LVH |
| QT | 384 | | |
| QTcB | 460 | | |
| QTcF | 433 | | |
| --AXIS-- | | | |
| P | | | |
| QRS | 33 | | |
| T | 184 | | |

- ABNORMAL ECG -

12 Lead; Standard Placement Unconfirmed Diagnosis




Device: Speed: 25 mm/sec Limb: 10 mm/mV Chest: 10.0 mm/mV F 60~ 0.15-150 Hz 100B CL P?